

Protocol for the Examination of Specimens From Patients With Cancers of the Pharynx

Version: 4.1.1.0

Protocol Posting Date: November 2021

CAP Laboratory Accreditation Program Protocol Required Use Date: March 2022

The changes included in this current protocol version affect accreditation requirements. The new deadline for implementing this protocol version is reflected in the above accreditation date.

For accreditation purposes, this protocol should be used for the following procedures AND tumor

typ	es:

Procedure	Description
Resection	Includes specimens designated pharynx (oropharynx, nasopharynx, hypopharynx) including the base of the tongue, tonsils, soft palate, and uvula
Tumor Type	Description
Carcinoma	Includes squamous cell carcinoma, neuroendocrine carcinoma, and minor salivary gland carcinoma
Mucosal Melanoma	

This protocol is NOT required for accreditation purposes for the following:

Procedure				
Biopsy				
Primary resection specimen	with no residual ca	ncer (eg, following neo	adjuvant therapy)	
Cytologic specimens				

The following tumor types should NOT be reported using this protocol:

Tumor Type
Sarcoma (consider the Soft Tissue protocol)
Lymphoma (consider the Hodgkin or non-Hodgkin Lymphoma protocols)

Authors

Raja R. Seethala, MD*; Ilan Weinreb, MD; Martin J. Bullock, MD; Diane L. Carlson, MD; Robert L. Ferris, MD, PhD; Louis B. Harrison, MD; Jonathan B. McHugh, MD; Jason Pettus, MD; Mary S. Richardson, MD, DDS; Jatin Shah, MD; Lester D.R.. Thompson, MD; Bruce M. Wenig, MD.

With guidance from the CAP Cancer and CAP Pathology Electronic Reporting Committees.

^{*} Denotes primary author.

Accreditation Requirements

This protocol can be utilized for a variety of procedures and tumor types for clinical care purposes. For accreditation purposes, only the definitive primary cancer resection specimen is required to have the core and conditional data elements reported in a synoptic format.

- <u>Core data elements</u> are required in reports to adequately describe appropriate malignancies. For accreditation purposes, essential data elements must be reported in all instances, even if the response is "not applicable" or "cannot be determined."
- <u>Conditional data elements</u> are only required to be reported if applicable as delineated in the protocol. For instance, the total number of lymph nodes examined must be reported, but only if nodes are present in the specimen.
- Optional data elements are identified with "+" and although not required for CAP accreditation purposes, may be considered for reporting as determined by local practice standards.

The use of this protocol is not required for recurrent tumors or for metastatic tumors that are resected at a different time than the primary tumor. Use of this protocol is also not required for pathology reviews performed at a second institution (ie, secondary consultation, second opinion, or review of outside case at second institution).

Synoptic Reporting

All core and conditionally required data elements outlined on the surgical case summary from this cancer protocol must be displayed in synoptic report format. Synoptic format is defined as:

- Data element: followed by its answer (response), outline format without the paired Data element: Response format is NOT considered synoptic.
- The data element should be represented in the report as it is listed in the case summary. The
 response for any data element may be modified from those listed in the case summary, including
 "Cannot be determined" if appropriate.
- Each diagnostic parameter pair (Data element: Response) is listed on a separate line or in a tabular format to achieve visual separation. The following exceptions are allowed to be listed on one line:
 - o Anatomic site or specimen, laterality, and procedure
 - Pathologic Stage Classification (pTNM) elements
 - Negative margins, as long as all negative margins are specifically enumerated where applicable
- The synoptic portion of the report can appear in the diagnosis section of the pathology report, at the end of the report or in a separate section, but all Data element: Responses must be listed together in one location

Organizations and pathologists may choose to list the required elements in any order, use additional methods in order to enhance or achieve visual separation, or add optional items within the synoptic report. The report may have required elements in a summary format elsewhere in the report IN ADDITION TO but not as replacement for the synoptic report ie, all required elements must be in the synoptic portion of the report in the format defined above.

Summary of Changes

v 4.1.1.0

- Remodeled Preexisting pleomorphic adenoma component question
- Changed nested Margin questions from Conditional to Required

Reporting Template

Protocol Posting Date: November 2021 Select a single response unless otherwise indicated.
CASE SUMMARY: (PHARYNX (OROPHARYNX, HYPOPHARYNX, NASOPHARYNX)) Standard(s): AJCC-UICC 8
SPECIMEN
Procedure (select all that apply) Excision Tonsillectomy Laryngopharyngectomy Neck (lymph node) dissection (specify): Other (specify): Not specified
TUMOR
Tumor Focality Unifocal Multifocal: Cannot be determined:
Multiple Primary Sites (e.g., oropharynx and nasopharynx) Not applicable (no additional primary site(s) present) Present: Please complete a separate checklist for each primary site
Tumor Site (Note A)
Oropharynx:
+Tumor Subsite (select all that apply) Palatine tonsil
Talatile tolish Tonsillar pillar or fossa
Base of tongue, including lingual tonsil
Soft palate
Uvula
Pharyngeal wall (posterior)
Vallecula Nasopharynx:
+Tumor Subsite (select all that apply)
Superior / Posterior
Lateral (including Rosenmuller fossa)
Nasopharyngeal tonsils (adenoids)
Hypopharynx:
+Tumor Subsite (select all that apply)
Piriform sinus
Postcricoid

Pharyngeal wall (posterior and / or lateral)
Other (specify):
Not specified
Tumor Laterality (select all that apply)
Left
Right
Midline
Not specified
Tumor Size
Greatest dimension in Centimeters (cm): cm
+Additional Dimension in Centimeters (cm): x cm
Cannot be determined (explain):
Preexisting Pleomorphic Adenoma Component (carcinoma ex pleomorphic adenoma) (Note B)
Present
Architectural Type
Required only for carcinomas of minor salivary glands
Carcinoma ex pleomorphic adenoma, minimally invasive
Carcinoma ex pleomorphic adenoma, invasive
Carcinoma ex pleomorphic adenoma, intracapsular (noninvasive)
Carcinoma ex pleomorphic adenoma, extent cannot be determined
Not applicable
Histologic Type (Note B)
Carcinomas of the Oropharynx and Hypopharynx
Human papillomavirus (HPV)-mediated (positive) squamous cell carcinoma (oropharynx only)
HPV-unrelated (negative) squamous cell carcinoma (oropharynx)
Oropharyngeal squamous cell carcinoma, HPV status unknown (see "ancillary studies" for additional
notes)
Hypopharyngeal squamous cell carcinoma
Squamous Cell Carcinoma and Variants (select all that apply)
Squamous Cell Carcinoma and Variants
Squamous cell carcinoma, conventional (keratinizing)
Squamous cell carcinoma, nonkeratinizing
Acantholytic squamous cell carcinoma
Adenosquamous carcinoma
Basaloid squamous cell carcinoma
Papillary squamous cell carcinoma
Spindle cell squamous carcinoma
Verrucous squamous cell carcinoma
Lymphoepithelial carcinoma (non-nasopharyngeal)
Carcinomas of the Nasopharynx
Keratinizing squamous cell carcinoma
Nonkeratinizing squamous cell carcinoma
Basaloid squamous cell carcinoma
Carcinomas of Minor Salivary Glands
Mucoepidermoid carcinoma, low grade
Mucoepidermoid carcinoma, intermediate grade

Mucoepidermoid carcinoma, high grade	and policy methods in accordant them 200% in which are a should releast action
# if multiple patterns present, select predominant pattern unit pattern	ess solid pattern is greater than 30%, in which case should select solid
Adenoid cystic carcinoma, tubular pattern#	
+Percentage of Solid Component	
Specify percentage:	%
Other (specify):	-
Cannot be determined	
Adenoid cystic carcinoma, cribriform pattern	#
+Percentage of Solid Component	,
Specify percentage:	%
Other (specify):	= ^*
Cannot be determined	
Adenoid cystic carcinoma, solid pattern#	
+Percentage of Solid Component	
Specify percentage:	0/0
Other (specify):	_ ^*
Cannot be determined	
Acinic cell carcinoma	
Polymorphous adenocarcinoma, classic, low	v grade
Polymorphous adenocarcinoma, classic, inte	· ·
Polymorphous adenocarcinoma, classic, hig	=
	cribriform adenocarcinoma of salivary origin), low grade
	cribriform adenocarcinoma of salivary origin),
intermediate grade	chibinoith adenocarcinoma of sanvary origin,
<u> </u>	cribriform adenocarcinoma of salivary origin), high grade
(Mammary analogue) Secretory carcinoma	cribinorm adenocarcinoma or sanvary origin, mgm grade
(Maintary analogue) Secretory carcinoma	
Epithelial-myoepithelial carcinoma	
(Hyalinizing) Clear cell adenocarcinoma	
Adenocarcinoma, not otherwise specified, lo	w grade
Adenocarcinoma, not otherwise specified, inAdenocarcinoma, not otherwise specified, in	
Adenocarcinoma, not otherwise specified, hi	
Basal cell adenocarcinoma	igit grade
Carcinosarcoma (true malignant mixed tumo)
Intraductal carcinoma, low grade	n)
Intraductal carcinoma, high grade	
Lymphoepithelial carcinoma	haliawa)
Myoepithelial carcinoma (malignant myoepit	nelioma)
Oncocytic carcinoma	
Adenocarcinomas (Non-Salivary Gland Type)	
Nasopharyngeal papillary adenocarcinoma Neuroendocrine Carcinoma	
Small cell neuroendocrine carcinoma, HPV r	negative.
Small cell neuroendocrine carcinoma, HPV	
Large cell neuroendocrine carcinoma, HPV	
Large cell neuroendocrine carcinoma, HPV	•
Mucosal melanoma	ροσιανο
Mucosal melanoma	

Other
Other histologic type not listed (specify):
Carcinoma, type cannot be determined:
+Histologic Type Comment:
Histologic Grade# (Note C)
The Histologic Grade section is required for squamous cell carcinomas (HPV-unrelated / negative) only.
Not applicable
G1, well differentiated
G2, moderately differentiated
G3, poorly differentiated
Other (specify):
GX, cannot be assessed:
+Tumor Extent (specify):
Lymphovascular Invasion
Not identified
Not identified Present
Cannot be determined:
Calliot be determined.
Perineural Invasion (Note D)
Not identified
Present
Cannot be determined:
+Tumor Comment:
MARGINS (Notes <u>E,F</u>)
Margin Status for Invasive Tumor
All margins negative for invasive tumor
Distance from Invasive Tumor to Closest Margin
Specify in Millimeters (mm)
Exact distance: mm
Greater than: mm
Less than 1 mm
Other (specify): Cannot be determined:
Closest Margin(s) to Invasive Tumor (per orientation, if possible)
Specify location(s) of closest margin(s):
Cannot be determined
+Other Close Margin(s) to Invasive Tumor
Specify location(s) and distance(s) of other close margin(s):
Cannot be determined
Invasive tumor present at margin
Margin(s) Involved by Invasive Tumor (per orientation, if possible)
Specify involved margin(s):
Cannot be determined

PP 3 33
Other (specify):
Cannot be determined:
Margin Status for Noninvasive Tumor
Applicable only to nonoropharyngeal and HPV-negative oropharyngeal squamous cell carcinoma and histologic variants
Not applicable
All margins negative for high grade dysplasia / in situ disease
Distance from Noninvasive Tumor to Closest Margin
Specify in Millimeters (mm)
Exact distance: mm
Greater than: mm
Less than 1 mm
Other (specify):
Cannot be determined:
Closest Margin(s) to Noninvasive Tumor (per orientation, if possible)
Specify location(s) of closest margin(s):
Cannot be determined
High grade dysplasia / in situ disease present at margin
Margin(s) Involved by Noninvasive Tumor (per orientation, if possible)
Specify involved margin(s):
Cannot be determined
Other (specify):
Cannot be determined:
+Margin Comment: REGIONAL LYMPH NODES (Note <u>G</u>)
Regional Lymph Node Status
Not applicable (no regional lymph nodes submitted or found)
Regional lymph nodes present
All regional lymph nodes negative for tumor
Tumor present in regional lymph node(s)
Number of Lymph Nodes with Tumor
Exact number (specify):
At least (specify):
Other (specify):
Cannot be determined
Laterality of Lymph Node(s) with Tumor (not applicable for mucosal melanoma) lpsilateral (including midline):
Contralateral:
Bilateral:
Cannot be determined:
Not applicable
Size of Largest Nodal Metastatic Deposit (not applicable for mucosal melanoma)
Specify in Centimeters (cm)
Exact size: cm
At least: cm
Greater than: cm

Less than: cm
Other (specify):
Cannot be determined:
Not applicable
Extranodal Extension (ENE)
Required only for HPV-unrelated / negative oropharyngeal and hypopharyngeal carcinomas
Not identified
Present
+Distance of ENE from Lymph Node Capsule
Specify in Millimeters (mm)
Éxact distance: mm
Greater than 2 mm (macroscopic ENE)
Less than or equal to 2 mm (microscopic ENE)
Less than 1 mm
Other (specify):
Cannot be determined:
Cannot be determined:
Not applicable
Other (specify):
Cannot be determined (explain):
Number of Lymph Nodes Examined
Exact number (specify):
At least (specify):
Other (specify):
Cannot be determined
+Regional Lymph Node Comment:
DISTANT METASTASIS
Distant Site(s) Involved, if applicable (select all that apply)
Not applicable
Lung:
Bone:
Brain:
Liver:
Other (specify):
Cannot be determined:
 -
PATHOLOGIC STAGE CLASSIFICATION (pTNM, AJCC 8th Edition) (Note H)
Reporting of pT, pN, and (when applicable) pM categories is based on information available to the pathologist at the time the report
is issued. As per the AJCC (Chapter 1, 8th Ed.) it is the managing physician's responsibility to establish the final pathologic stage
based upon all pertinent information, including but potentially not limited to this pathology report.
TRIBE Decembers (coloct all that apply)
TNM Descriptors (select all that apply)
Not applicable
Not applicable m (multiple primary tumors)
Not applicable

Pathologic Stage Classification (Note <u>H</u>)	
For All Carcinomas	
pT Category and pN Category	
For HPV-Mediated (Positive) Oropharynx	
pT Category	
pT0: No primary identified	
pT1: Tumor 2 cm or smaller in greatest dimension	
pT2: Tumor larger than 2 cm but not larger than 4 cm in greatest dimension	
pT3: Tumor larger than 4 cm in greatest dimension or extension to lingual surface of epiglottis	3
pT4: Moderately advanced local disease. Tumor invades the larynx, extrinsic muscle of tongu	ıe,
medial pterygoid, hard palate, or mandible or beyond#	
Mucosal extension to lingual surface of epiglottis from primary tumors of the base of the tongue and vallecula does not	
constitute invasion of larynx.	
pN Category	
pN not assigned (no nodes submitted or found)	
pN not assigned (cannot be determined based on available pathological information)	
pN0: No regional lymph node metastasis	
pN1: Metastasis in 4 or fewer lymph nodes	
pN2: Metastasis in more than 4 lymph nodes	
For HPV-Unrelated (Negative) Oropharynx	
pT Category	
pT not assigned (cannot be determined based on available pathological information)	
pTis: Carcinoma *in situ*	
pT1: Tumor 2 cm or smaller in greatest dimension	
pT2: Tumor larger than 2 cm but not larger than 4 cm in greatest dimension	
pT3: Tumor larger than 4 cm in greatest dimension or extension to lingual surface of epiglottis	3
pT4: Moderately advanced or very advanced local disease	
# Mucosal extension to lingual surface of epiglottis from primary tumors of the base of the tongue and vallecula does not	
constitute invasion of larynx	
pT4a: Moderately advanced local disease. Tumor invades larynx, extrinsic muscle of tongue,	
medial pterygoid muscles, hard palate, or mandible#	
pT4b: Very advanced local disease. Tumor invades lateral pterygoid muscle, pterygoid plates	,
lateral nasopharynx, or skull base, or encases carotid artery	
pT4 (subcategory cannot be determined)	
pN Category#	
pN not assigned (no nodes submitted or found)	
pN not assigned (cannot be determined based on available pathological information)	
Measurement of the metastatic focus in the lymph nodes is based on the largest metastatic deposit size, which may include the deposit size and the state of the s	le
matted or fused lymph nodes. # Midline nodes are considered ipsilateral nodes.	
Pathological ENE should be recorded as ENE(-) or ENE(+).	
pN0: No regional lymph node metastasis	
pN1: Metastasis in a single ipsilateral lymph node, 3 cm or smaller in greatest dimension and	
ENE(-)	
pN2: Metastasis in a single ipsilateral lymph node, 3 cm or smaller in greatest dimension and ENE(+); or larger than 3 cm	but
not larger than 6 cm in greatest dimension and ENE(-); or metastases in multiple ipsilateral lymph nodes, none larger than	
cm in greatest dimension and ENE(-); or in bilateral or contralateral lymph node(s), none larger than 6 cm in greatest	
dimension and ENE(-)	
pN2a: Metastasis in single ipsilateral node 3 cm or smaller in greatest dimension and ENE(+)	,
OR a single ipsilateral node larger than 3 cm but not larger than 6 cm in greatest dimension and	
ENE(-)	

pN2b: Metastases in multiple ipsilateral nodes, none larger than 6 cm in greatest dimension and ENE(-)
pN2c: Metastases in bilateral or contralateral lymph node(s), none larger than 6 cm in greatest
dimension and ENE(-)
pN2 (subcategory cannot be determined) pN3: Metastasis in a lymph node larger than 6 cm in greatest dimension and ENE(-); OR in a single ipsilateral node larger than 3 cm in greatest dimension and ENE(+); OR multiple ipsilateral, contralateral or bilateral nodes, any with ENE(+); OR a single contralateral node 3 cm or smaller and ENE(+); OR a single contralateral node of any size and ENE(+) pN3a: Metastasis in a lymph node larger than 6 cm in greatest dimension and ENE(-) pN3b: Metastasis in a single ipsilateral node larger than 3 cm in greatest dimension and
ENE(+); OR multiple ipsilateral, contralateral or bilateral nodes any with ENE(+); OR a single
contralateral node of any size and ENE(+)
pN3 (subcategory cannot be determined)
For Nasopharynx
pT Category
pT not assigned (cannot be determined based on available pathological information) pT0: No evidence of primary tumor, but EBV-positive cervical node(s) involvement
pT1: Tumor confined to nasopharynx, or extension to oropharynx and / or nasal cavity without parapharyngeal involvement#
pT2: Tumor with extension to parapharyngeal space, and / or adjacent soft tissue involvement (medial pterygoid, lateral pterygoid, prevertebral muscles)
pT3: Tumor with infiltration of bony structures at skull base, cervical vertebra, pterygoid
structures, and / or paranasal sinuses
pT4: Tumor with intracranial extension, involvement of cranial nerves, hypopharynx, orbit,
parotid gland, and / or extensive soft tissue infiltration beyond the lateral surface of the lateral
pterygoid muscle
pN Category
pN not assigned (no nodes submitted or found)
pN not assigned (cannot be determined based on available pathological information)
pN0: No regional lymph node metastasis
pN1: Unilateral metastasis in cervical lymph node(s) and / or unilateral or bilateral metastasis in retropharyngeal lymph node(s), 6 cm or smaller in greatest dimension, above the caudal border of
cricoid cartilage
pN2: Bilateral metastasis in cervical lymph node(s), 6 cm or smaller in greatest dimension, above the caudal border of cricoid cartilage
pN3: Unilateral or bilateral metastasis in cervical lymph node(s), larger than 6 cm in greatest
dimension, and / or extension below the caudal border of cricoid cartilage
For Hypopharynx
pT Category
pT not assigned (cannot be determined based on available pathological information)
pTis: Carcinoma *in situ*
pT1: Tumor limited to one subsite of hypopharynx and / or 2 cm or smaller in greatest
dimension
pT2: Tumor invades more than one subsite of hypopharynx or an adjacent site, or measures
larger than 2 cm but not larger than 4 cm in greatest dimension without fixation of hemilarynx
pT3: Tumor measures larger than 4 cm in greatest dimension or with fixation of hemilarynx or
extension to esophageal mucosa
pT4: Moderately advanced and very advanced local disease
pT4a: Moderately advanced local disease. Tumor invades thyroid / cricoid cartilage, hyoid bone, thyroid gland, esophageal muscle or central compartment soft tissue

pT4b: Very advanced local disease. Tumor invades prevertebral fascia, encases carotid artery,
or involves mediastinal structures
pT4 (subcategory cannot be determined)
pN Category
pN not assigned (no nodes submitted or found)
pN not assigned (cannot be determined based on available pathological information)
Midline nodes are considered ipsilateral nodes.
Pathological ENE should be recorded as ENE(-) or ENE(+).
Measurement of the metastatic focus in the lymph nodes is based on the largest metastatic deposit size, which may include matted or fused lymph nodes.
pN0: No regional lymph node metastasis
pN1: Metastasis in a single ipsilateral lymph node, 3 cm or smaller in greatest dimension and
ENE(-)
pN2: Metastasis in a single ipsilateral lymph node, 3 cm or smaller in greatest dimension and ENE(+); OR larger than 3 cm
but not larger than 6 cm in greatest dimension and ENE(-); OR metastases in multiple ipsilateral lymph nodes, none larger than 6 cm in greatest dimension and ENE(-); OR in bilateral or contralateral lymph node(s), none larger than 6 cm in greatest dimension and ENE(-)
pN2a: Metastasis in single ipsilateral node 3 cm or smaller in greatest dimension and ENE(+);
OR a single ipsilateral node larger than 3 cm but not larger than 6 cm in greatest dimension and
ENE(-)
pN2b: Metastasis in multiple ipsilateral nodes, none larger than 6 cm in greatest dimension and
ENE(-)
pN2c: Metastasis in bilateral or contralateral lymph node(s), none larger than 6 cm in greatest
dimension and ENE(-)
pN2 (subcategory cannot be determined)
pN3: Metastasis in a lymph node larger than 6 cm in greatest dimension and ENE(-); or in a single ipsilateral node larger
than 3 cm in greatest dimension and ENE(+); or multiple ipsilateral, contralateral or bilateral nodes, any with ENE(+); or a
single contralateral node of any size and ENE(+)
pN3a: Metastasis in a lymph node larger than 6 cm in greatest dimension and ENE(-)
pN3b: Metastasis in a single ipsilateral node larger than 3 cm in greatest dimension and
ENE(+); or multiple ipsilateral, contralateral or bilateral nodes any with ENE(+); or a single
contralateral node of any size and ENE(+)
pN3 (subcategory cannot be determined)
M Category (required only if confirmed pathologically)
Not applicable - pM cannot be determined from the submitted specimen(s)
pM1: Distant metastasis
For Mucosal Melanoma
T Category
pT3: Tumors limited to the mucosa and immediately underlying soft tissue, regardless of thickness
r greatest dimension; for example, polypoid nasal disease, pigmented or nonpigmented lesions of the
ral cavity, pharynx, or larynx
T4: Moderately advanced or very advanced disease
pT4a: Moderately advanced disease. Tumor involving deep soft tissue, cartilage, bone, or
verlying skin.
pT4b: Very advanced disease. Tumor involving brain, dura, skull base, lower cranial nerves (IX, X
(I, XII), masticator space, carotid artery, prevertebral space, or mediastinal structures.
pT4 (subcategory cannot be determined)
N Category
pN not assigned (no nodes submitted or found)
pN not assigned (cannot be determined based on available pathological information)
pN0: No regional lymph node metastasis

aNA. Danisa al hasabara da matasta a a masart
pN1: Regional lymph node metastases present
pM Category (required only if confirmed pathologically)Not applicable - pM cannot be determined from the submitted specimen(s)
pM1: Distant metastasis
pwit. Distant metastasis
ADDITIONAL FINDINGS (Note I)
+Additional Findings (select all that apply)
Applicable only to nonoropharyngeal and HPV-negative oropharyngeal squamous cell carcinoma and histologic variants, and
required only if margins uninvolved by invasive carcinoma.
None identified
Keratinizing dysplasia, mild#
Keratinizing dysplasia, moderate#
Keratinizing dysplasia, severe (carcinoma in situ)#
Nonkeratinizing dysplasia, mild#
Nonkeratinizing dysplasia, mild# Nonkeratinizing dysplasia, moderate# Nonkeratinizing dysplasia, severe (carcinoma in situ)# Inflammation (specify type): Squamous metaplasia
Nonkeratinizing dysplasia, severe (carcinoma in situ)#
Inflammation (specify type):
Oquamous metapiasia
Epithelial hyperplasia
Colonization, fungal
Colonization, bacterial
Other (specify):
SPECIAL STUDIES
SPECIAL STUDIES
For reporting molecular testing and other cancer biomarker testing results, the CAP Head and Neck Biomarker Template should be
For reporting molecular testing and other cancer biomarker testing results, the CAP Head and Neck Biomarker Template should be used. Pending biomarker studies should be listed in the Comments section of this report. Note that some form of high-risk HPV testing
For reporting molecular testing and other cancer biomarker testing results, the CAP Head and Neck Biomarker Template should be used. Pending biomarker studies should be listed in the Comments section of this report. Note that some form of high-risk HPV testing is required for staging of oropharyngeal squamous cell carcinoma.
For reporting molecular testing and other cancer biomarker testing results, the CAP Head and Neck Biomarker Template should be used. Pending biomarker studies should be listed in the Comments section of this report. Note that some form of high-risk HPV testing is required for staging of oropharyngeal squamous cell carcinoma. It is highly recommended to perform p16 or other form of HPV testing prior to submitting the pT and pN sections of the synoptic
For reporting molecular testing and other cancer biomarker testing results, the CAP Head and Neck Biomarker Template should be used. Pending biomarker studies should be listed in the Comments section of this report. Note that some form of high-risk HPV testing is required for staging of oropharyngeal squamous cell carcinoma.
For reporting molecular testing and other cancer biomarker testing results, the CAP Head and Neck Biomarker Template should be used. Pending biomarker studies should be listed in the Comments section of this report. Note that some form of high-risk HPV testing is required for staging of oropharyngeal squamous cell carcinoma. It is highly recommended to perform p16 or other form of HPV testing prior to submitting the pT and pN sections of the synoptic checklist rather than listing the status as pending. Using the "Oropharyngeal squamous cell carcinoma, HPV status unknown" option simply because of a lack of access to these tests is highly discouraged. A consultation to another testing center prior to sign out is highly advised in order to use the correct staging system. In the event of an equivocal p16 or HPV test, or insufficient remaining tissue,
For reporting molecular testing and other cancer biomarker testing results, the CAP Head and Neck Biomarker Template should be used. Pending biomarker studies should be listed in the Comments section of this report. Note that some form of high-risk HPV testing is required for staging of oropharyngeal squamous cell carcinoma. It is highly recommended to perform p16 or other form of HPV testing prior to submitting the pT and pN sections of the synoptic checklist rather than listing the status as pending. Using the "Oropharyngeal squamous cell carcinoma, HPV status unknown" option simply because of a lack of access to these tests is highly discouraged. A consultation to another testing center prior to sign out is highly advised in order to use the correct staging system. In the event of an equivocal p16 or HPV test, or insufficient remaining tissue, the use of "Oropharyngeal squamous cell carcinoma, HPV status unknown" is appropriate. The recommendation in these instances
For reporting molecular testing and other cancer biomarker testing results, the CAP Head and Neck Biomarker Template should be used. Pending biomarker studies should be listed in the Comments section of this report. Note that some form of high-risk HPV testing is required for staging of oropharyngeal squamous cell carcinoma. It is highly recommended to perform p16 or other form of HPV testing prior to submitting the pT and pN sections of the synoptic checklist rather than listing the status as pending. Using the "Oropharyngeal squamous cell carcinoma, HPV status unknown" option simply because of a lack of access to these tests is highly discouraged. A consultation to another testing center prior to sign out is highly advised in order to use the correct staging system. In the event of an equivocal p16 or HPV test, or insufficient remaining tissue,
For reporting molecular testing and other cancer biomarker testing results, the CAP Head and Neck Biomarker Template should be used. Pending biomarker studies should be listed in the Comments section of this report. Note that some form of high-risk HPV testing is required for staging of oropharyngeal squamous cell carcinoma. It is highly recommended to perform p16 or other form of HPV testing prior to submitting the pT and pN sections of the synoptic checklist rather than listing the status as pending. Using the "Oropharyngeal squamous cell carcinoma, HPV status unknown" option simply because of a lack of access to these tests is highly discouraged. A consultation to another testing center prior to sign out is highly advised in order to use the correct staging system. In the event of an equivocal p16 or HPV test, or insufficient remaining tissue, the use of "Oropharyngeal squamous cell carcinoma, HPV status unknown" is appropriate. The recommendation in these instances is to test a separate sample, if available, and otherwise the staging system defaults to the HPV negative pT and pN criteria (although the tumor should NOT be labeled HPV negative).
For reporting molecular testing and other cancer biomarker testing results, the CAP Head and Neck Biomarker Template should be used. Pending biomarker studies should be listed in the Comments section of this report. Note that some form of high-risk HPV testing is required for staging of oropharyngeal squamous cell carcinoma. It is highly recommended to perform p16 or other form of HPV testing prior to submitting the pT and pN sections of the synoptic checklist rather than listing the status as pending. Using the "Oropharyngeal squamous cell carcinoma, HPV status unknown" option simply because of a lack of access to these tests is highly discouraged. A consultation to another testing center prior to sign out is highly advised in order to use the correct staging system. In the event of an equivocal p16 or HPV test, or insufficient remaining tissue, the use of "Oropharyngeal squamous cell carcinoma, HPV status unknown" is appropriate. The recommendation in these instances is to test a separate sample, if available, and otherwise the staging system defaults to the HPV negative pT and pN criteria (although the tumor should NOT be labeled HPV negative). Ancillary Studies Performed (select all that apply)
For reporting molecular testing and other cancer biomarker testing results, the CAP Head and Neck Biomarker Template should be used. Pending biomarker studies should be listed in the Comments section of this report. Note that some form of high-risk HPV testing is required for staging of oropharyngeal squamous cell carcinoma. It is highly recommended to perform p16 or other form of HPV testing prior to submitting the pT and pN sections of the synoptic checklist rather than listing the status as pending. Using the "Oropharyngeal squamous cell carcinoma, HPV status unknown" option simply because of a lack of access to these tests is highly discouraged. A consultation to another testing center prior to sign out is highly advised in order to use the correct staging system. In the event of an equivocal p16 or HPV test, or insufficient remaining tissue, the use of "Oropharyngeal squamous cell carcinoma, HPV status unknown" is appropriate. The recommendation in these instances is to test a separate sample, if available, and otherwise the staging system defaults to the HPV negative pT and pN criteria (although the tumor should NOT be labeled HPV negative). Ancillary Studies Performed (select all that apply) Not applicable
For reporting molecular testing and other cancer biomarker testing results, the CAP Head and Neck Biomarker Template should be used. Pending biomarker studies should be listed in the Comments section of this report. Note that some form of high-risk HPV testing is required for staging of oropharyngeal squamous cell carcinoma. It is highly recommended to perform p16 or other form of HPV testing prior to submitting the pT and pN sections of the synoptic checklist rather than listing the status as pending. Using the "Oropharyngeal squamous cell carcinoma, HPV status unknown" option simply because of a lack of access to these tests is highly discouraged. A consultation to another testing center prior to sign out is highly advised in order to use the correct staging system. In the event of an equivocal p16 or HPV test, or insufficient remaining tissue, the use of "Oropharyngeal squamous cell carcinoma, HPV status unknown" is appropriate. The recommendation in these instances is to test a separate sample, if available, and otherwise the staging system defaults to the HPV negative pT and pN criteria (although the tumor should NOT be labeled HPV negative). Ancillary Studies Performed (select all that apply) Not applicable p16 by immunohistochemistry (IHC)
For reporting molecular testing and other cancer biomarker testing results, the CAP Head and Neck Biomarker Template should be used. Pending biomarker studies should be listed in the Comments section of this report. Note that some form of high-risk HPV testing is required for staging of oropharyngeal squamous cell carcinoma. It is highly recommended to perform p16 or other form of HPV testing prior to submitting the pT and pN sections of the synoptic checklist rather than listing the status as pending. Using the "Oropharyngeal squamous cell carcinoma, HPV status unknown" option simply because of a lack of access to these tests is highly discouraged. A consultation to another testing center prior to sign out is highly advised in order to use the correct staging system. In the event of an equivocal p16 or HPV test, or insufficient remaining tissue, the use of "Oropharyngeal squamous cell carcinoma, HPV status unknown" is appropriate. The recommendation in these instances is to test a separate sample, if available, and otherwise the staging system defaults to the HPV negative pT and pN criteria (although the tumor should NOT be labeled HPV negative). Ancillary Studies Performed (select all that apply) Not applicable p16 by immunohistochemistry (IHC) p16 IHC Results
For reporting molecular testing and other cancer biomarker testing results, the CAP Head and Neck Biomarker Template should be used. Pending biomarker studies should be listed in the Comments section of this report. Note that some form of high-risk HPV testing is required for staging of oropharyngeal squamous cell carcinoma. It is highly recommended to perform p16 or other form of HPV testing prior to submitting the pT and pN sections of the synoptic checklist rather than listing the status as pending. Using the "Oropharyngeal squamous cell carcinoma, HPV status unknown" option simply because of a lack of access to these tests is highly discouraged. A consultation to another testing center prior to sign out is highly advised in order to use the correct staging system. In the event of an equivocal p16 or HPV test, or insufficient remaining tissue, the use of "Oropharyngeal squamous cell carcinoma, HPV status unknown" is appropriate. The recommendation in these instances is to test a separate sample, if available, and otherwise the staging system defaults to the HPV negative pT and pN criteria (although the tumor should NOT be labeled HPV negative). Ancillary Studies Performed (select all that apply) Not applicable p16 by immunohistochemistry (IHC) p16 IHC Results Negative
For reporting molecular testing and other cancer biomarker testing results, the CAP Head and Neck Biomarker Template should be used. Pending biomarker studies should be listed in the Comments section of this report. Note that some form of high-risk HPV testing is required for staging of oropharyngeal squamous cell carcinoma. It is highly recommended to perform p16 or other form of HPV testing prior to submitting the pT and pN sections of the synoptic checklist rather than listing the status as pending. Using the "Oropharyngeal squamous cell carcinoma, HPV status unknown" option simply because of a lack of access to these tests is highly discouraged. A consultation to another testing center prior to sign out is highly advised in order to use the correct staging system. In the event of an equivocal p16 or HPV test, or insufficient remaining tissue, the use of "Oropharyngeal squamous cell carcinoma, HPV status unknown" is appropriate. The recommendation in these instances is to test a separate sample, if available, and otherwise the staging system defaults to the HPV negative pT and pN criteria (although the tumor should NOT be labeled HPV negative). Ancillary Studies Performed (select all that apply) Not applicable p16 lHC Results Negative Positive (greater than 70%) nuclear and cytoplasmic staining: Positive (greater than 70%) nuclear and cytoplasmic staining:
For reporting molecular testing and other cancer biomarker testing results, the CAP Head and Neck Biomarker Template should be used. Pending biomarker studies should be listed in the Comments section of this report. Note that some form of high-risk HPV testing is required for staging of oropharyngeal squamous cell carcinoma. It is highly recommended to perform p16 or other form of HPV testing prior to submitting the pT and pN sections of the synoptic checklist rather than listing the status as pending. Using the "Oropharyngeal squamous cell carcinoma, HPV status unknown" option simply because of a lack of access to these tests is highly discouraged. A consultation to another testing center prior to sign out is highly advised in order to use the correct staging system. In the event of an equivocal p16 or HPV test, or insufficient remaining tissue, the use of "Oropharyngeal squamous cell carcinoma, HPV status unknown" is appropriate. The recommendation in these instances is to test a separate sample, if available, and otherwise the staging system defaults to the HPV negative pT and pN criteria (although the tumor should NOT be labeled HPV negative). Ancillary Studies Performed (select all that apply) Not applicable p16 by immunohistochemistry (IHC) p16 IHC Results Negative Positive (greater than 70%) nuclear and cytoplasmic staining: Cannot be determined (explain):
For reporting molecular testing and other cancer biomarker testing results, the CAP Head and Neck Biomarker Template should be used. Pending biomarker studies should be listed in the Comments section of this report. Note that some form of high-risk HPV testing is required for staging of oropharyngeal squamous cell carcinoma. It is highly recommended to perform p16 or other form of HPV testing prior to submitting the pT and pN sections of the synoptic checklist rather than listing the status as pending. Using the "Oropharyngeal squamous cell carcinoma, HPV status unknown" option simply because of a lack of access to these tests is highly discouraged. A consultation to another testing center prior to sign out is highly advised in order to use the correct staging system. In the event of an equivocal p16 or HPV test, or insufficient remaining tissue, the use of "Oropharyngeal squamous cell carcinoma, HPV status unknown" is appropriate. The recommendation in these instances is to test a separate sample, if available, and otherwise the staging system defaults to the HPV negative pT and pN criteria (although the tumor should NOT be labeled HPV negative). Ancillary Studies Performed (select all that apply) Not applicable p16 IHC Results Negative Positive (greater than 70%) nuclear and cytoplasmic staining: Cannot be determined (explain): Human papillomavirus (HPV) by in situ hybridization (ISH)
For reporting molecular testing and other cancer biomarker testing results, the CAP Head and Neck Biomarker Template should be used. Pending biomarker studies should be listed in the Comments section of this report. Note that some form of high-risk HPV testing is required for staging of oropharyngeal squamous cell carcinoma. It is highly recommended to perform p16 or other form of HPV testing prior to submitting the pT and pN sections of the synoptic checklist rather than listing the status as pending. Using the "Oropharyngeal squamous cell carcinoma, HPV status unknown" option simply because of a lack of access to these tests is highly discouraged. A consultation to another testing center prior to sign out is highly advised in order to use the correct staging system. In the event of an equivocal p16 or HPV test, or insufficient remaining tissue, the use of "Oropharyngeal squamous cell carcinoma, HPV status unknown" is appropriate. The recommendation in these instances is to test a separate sample, if available, and otherwise the staging system defaults to the HPV negative pT and pN criteria (although the tumor should NOT be labeled HPV negative). Ancillary Studies Performed (select all that apply) Not applicable p16 by immunohistochemistry (IHC) p16 IHC Results Negative Positive (greater than 70%) nuclear and cytoplasmic staining: Cannot be determined (explain):
For reporting molecular testing and other cancer biomarker testing results, the CAP Head and Neck Biomarker Template should be used. Pending biomarker studies should be listed in the Comments section of this report. Note that some form of high-risk HPV testing is required for staging of oropharyngeal squamous cell carcinoma. It is highly recommended to perform p16 or other form of HPV testing prior to submitting the pT and pN sections of the synoptic checklist rather than listing the status as pending. Using the "Oropharyngeal squamous cell carcinoma, HPV status unknown" option simply because of a lack of access to these tests is highly discouraged. A consultation to another testing center prior to sign out is highly advised in order to use the correct staging system. In the event of an equivocal p16 or HPV test, or insufficient remaining tissue, the use of "Oropharyngeal squamous cell carcinoma, HPV status unknown" is appropriate. The recommendation in these instances is to test a separate sample, if available, and otherwise the staging system defaults to the HPV negative pT and pN criteria (although the tumor should NOT be labeled HPV negative). Ancillary Studies Performed (select all that apply) Not applicable p16 lHC Results Negative Positive (greater than 70%) nuclear and cytoplasmic staining: Cannot be determined (explain): Human papillomavirus (HPV) by in situ hybridization (ISH) HPV Type (specify):
For reporting molecular testing and other cancer biomarker testing results, the CAP Head and Neck Biomarker Template should be used. Pending biomarker studies should be listed in the Comments section of this report. Note that some form of high-risk HPV testing is required for staging of oropharyngeal squamous cell carcinoma. It is highly recommended to perform p16 or other form of HPV testing prior to submitting the pT and pN sections of the synoptic checklist rather than listing the status as pending. Using the "Oropharyngeal squamous cell carcinoma, HPV status unknown" option simply because of a lack of access to these tests is highly discouraged. A consultation to another testing center prior to sign out is highly advised in order to use the correct staging system. In the event of an equivocal p16 or HPV test, or insufficient remaining tissue, the use of "Oropharyngeal squamous cell carcinoma, HPV status unknown" is appropriate. The recommendation in these instances is to test a separate sample, if available, and otherwise the staging system defaults to the HPV negative pT and pN criteria (although the tumor should NOT be labeled HPV negative). Ancillary Studies Performed (select all that apply) Not applicable p16 by immunohistochemistry (IHC) p16 IHC Results Negative Positive (greater than 70%) nuclear and cytoplasmic staining: Cannot be determined (explain): Human papillomavirus (HPV) by in situ hybridization (ISH) HPV Type (specify): HPV ISH Results Negative
For reporting molecular testing and other cancer biomarker testing results, the CAP Head and Neck Biomarker Template should be used. Pending biomarker studies should be listed in the Comments section of this report. Note that some form of high-risk HPV testing is required for staging of oropharyngeal squamous cell carcinoma. It is highly recommended to perform p16 or other form of HPV testing prior to submitting the pT and pN sections of the synoptic checklist rather than listing the status as pending. Using the "Oropharyngeal squamous cell carcinoma, HPV status unknown" option simply because of a lack of access to these tests is highly discouraged. A consultation to another testing center prior to sign out is highly advised in order to use the correct staging system. In the event of an equivocal p16 or HPV test, or insufficient remaining tissue, the use of "Oropharyngeal squamous cell carcinoma, HPV status unknown" is appropriate. The recommendation in these instances is to test a separate sample, if available, and otherwise the staging system defaults to the HPV negative pT and pN criteria (although the tumor should NOT be labeled HPV negative). Ancillary Studies Performed (select all that apply) Not applicable p16 by immunohistochemistry (IHC) p16 IHC Results Negative Positive (greater than 70%) nuclear and cytoplasmic staining: Cannot be determined (explain): Human papillomavirus (HPV) by in situ hybridization (ISH) HPV Type (specify): HPV ISH Results
For reporting molecular testing and other cancer biomarker testing results, the CAP Head and Neck Biomarker Template should be used. Pending biomarker studies should be listed in the Comments section of this report. Note that some form of high-risk HPV testing is required for staging of oropharyngeal squamous cell carcinoma. It is highly recommended to perform p16 or other form of HPV testing prior to submitting the pT and pN sections of the synoptic checklist rather than listing the status as pending. Using the "Oropharyngeal squamous cell carcinoma, HPV status unknown" option simply because of a lack of access to these tests is highly discouraged. A consultation to another testing center prior to sign out is highly advised in order to use the correct staging system. In the event of an equivocal p16 or HPV test, or insufficient remaining tissue, the use of "Oropharyngeal squamous cell carcinoma, HPV status unknown" is appropriate. The recommendation in these instances is to test a separate sample, if available, and otherwise the staging system defaults to the HPV negative pT and pN criteria (although the tumor should NOT be labeled HPV negative). Ancillary Studies Performed (select all that apply) Not applicable p16 by immunohistochemistry (IHC) p16 IHC Results Negative Positive (greater than 70%) nuclear and cytoplasmic staining: Cannot be determined (explain): Human papillomavirus (HPV) by in situ hybridization (ISH) HPV Type (specify): HPV ISH Results Negative Positive: Positive:

Mixed
Other (specify):
Cannot be determined (explain):
Human papillomavirus (HPV) by polymerase chain reaction (PCR)
HPV Type (specify):
HPV PCR Results
Negative
Positive:
Cannot be determined (explain):
Epstein-Barr virus (EBV) (specify methodology, e.g. Epstein Barr virus encoded RNA [EBER], other):
EBV Results
Negative
Positive:
Cannot be determined (explain):
Other studies (specify):
Pending studies (specify):
Not specified
Not performed:
COMMENTS
Comment(s):

Explanatory Notes

A. Anatomical Sites and Subsites for Pharynx

The pharynx is divided into 3 parts including the nasopharynx, oropharynx, and hypopharynx (Figure 1).

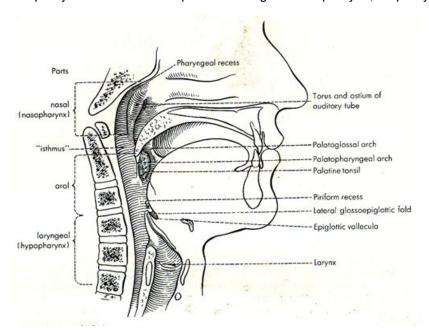

Figure 1. Anatomic subdivisions and "contents" of the pharynx. From Hollinshead WH. *Anatomy for Surgeons: The Head and Neck*. 3rd ed. Philadelphia, PA: Lippincott, Williams & Wilkins; 1982. Reproduced with permission (http://lww.com).

Oropharynx (Figure 1)

The oropharynx is the portion of the continuity of the pharynx extending from the plane of the superior surface of the soft palate to the superior surface of the hyoid bone or floor of the vallecula. The contents of the oropharynx include:

- soft palate
- palatine tonsils
- anterior and posterior tonsillar pillars
- tonsillar fossa and tonsillar (faucial) pillars
- uvula
- base of tongue, including the lingual tonsils
- vallecula
- posterior oropharyngeal wall

Nasopharynx (Figure 1)

The nasopharynx is situated behind the nasal cavity and above the soft palate; it begins anteriorly at the posterior choana and extends along the plane of the airway to the level of the free border of the soft palate. The contents of the nasopharynx include:

- nasopharyngeal tonsils (adenoids) lie along the posterior and lateral of the nasopharynx
- orifice of Eustachian tube lies along the lateral aspects of the nasopharyngeal wall

fossa of Rosenmüller

Hypopharynx (Figure 1)

The hypopharynx is the portion of the pharynx extending from the plane of the superior border of the hyoid bone (or floor of the vallecula) to the plane corresponding to the lower border of the cricoid cartilage. The contents of the hypopharynx include:

- piriform sinus (right and left) represents part of the hypopharynx which expands bilaterally and forward around the sides of the larynx and lies between the larynx and the thyroid cartilage
- lateral and posterior hypopharyngeal walls
- postcricoid region extending from the level of the arytenoid cartilage and connecting folds to the inferior border of the cricoid cartilage; it connects the 2 piriform sinuses, thereby forming the anterior wall of the hypopharynx

Waldeyer ring is formed by a ring or group of extranodal lymphoid tissues about the upper end of the pharynx (Figure 2) which consists of the:

- palatine tonsils
- pharyngeal tonsils (adenoids)
- base of tongue/lingual tonsils
- adjacent submucosal lymphatics

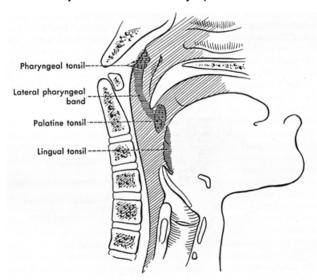

Figure 2. Waldeyer tonsillar tissues. From Hollinshead WH. *Anatomy for Surgeons: The Head and Neck.* 3rd ed. Philadelphia, PA: Lippincott, Williams & Wilkins; 1982. Reproduced with permission (http://lww.com).

References

- 1. Lydiatt WM, Ridge JA, Patel SG, et al. Oropharynx (p16 -) and hypopharynx. In: Amin MB, ed. AJCC Cancer Staging Manual. 8th ed. New York, NY: Springer; 2017.
- 2. O'Sullivan B, Lydiatt WM, Haughey BH, Brandwein-Gensler MS, Glastonbury CM, Shah JP. HPV mediated (p16+) oropharyngeal cancer. In: Amin MB, ed. AJCC Cancer Staging Manual. 8th ed. New York, NY: Springer; 2017.
- 3. Lee AWM, Lydiatt WM, Colevas AD, et al. Nasopharynx. In: Amin MB, ed. AJCC Cancer Staging Manual. 8th ed. New York, NY: Springer; 2017.

B. Histologic Type

A modification of the WHO classification of carcinomas of the oropharynx,^{1,2} the nasopharynx,³ and the hypopharynx^{4,5} is shown below. This list may not be complete. This protocol applies only to carcinomas and melanomas and does not apply to lymphomas or sarcomas.

Carcinomas of the Oropharynx and Hypopharynx

Squamous cell carcinoma

Human papillomavirus (HPV)-mediated (positive) squamous cell carcinoma (oropharynx only)# HPV-unrelated (negative) squamous cell carcinoma (oropharynx and hypopharynx)#

Variants of Squamous Cell Carcinoma

Keratinizing

Nonkeratinizing

Acantholytic squamous cell carcinoma

Adenosquamous carcinoma

Basaloid squamous cell carcinoma

Papillary squamous cell carcinoma

Spindle cell squamous cell carcinoma

Verrucous squamous cell carcinoma

Lymphoepithelial carcinoma

Carcinomas of the Nasopharynx

Keratinizing squamous cell carcinoma

Nonkeratinizing squamous cell carcinoma

Basaloid squamous cell carcinoma

Adenocarcinomas Non-Salivary Gland Type

Nasopharyngeal papillary adenocarcinoma, low-grade

Carcinomas of the Minor Salivary Glands

The histologic classification recommended is a modification of the WHO classification of salivary gland tumors. Additional entities are covered in the major salivary gland protocol.

Mucoepidermoid carcinoma

Adenoid cystic carcinoma

Acinic cell carcinoma

Polymorphous adenocarcinoma

(Mammary analogue) secretory carcinoma

Salivary duct carcinoma

Carcinoma ex pleomorphic adenoma

Epithelial-myoepithelial carcinoma

(Hyalinizing) clear cell carcinoma

Adenocarcinoma, not otherwise specified

Basal cell adenocarcinoma

Carcinosarcoma

Intraductal carcinoma

Lymphoepithelial carcinoma

Myoepithelial carcinoma

Oncocytic carcinoma

^{*}Modification based on separation of HPV-mediated (positive) and HPV-unrelated (negative) oropharyngeal squamous cell carcinoma in the AJCC 8th edition and WHO 4th edition. 1.6.7

Neuroendocrine Carcinoma

Small cell neuroendocrine carcinoma, HPV negative Small cell neuroendocrine carcinoma, HPV positive Large cell neuroendocrine carcinoma, HPV negative Large cell neuroendocrine carcinoma, HPV positive

Mucosal Melanoma

References

- 1. El-Naggar AK, Takata T. Tumours of the oropharynx (base of tongue, tonsils, adenoids). In: El-Naggar AK, Chan JKC, Grandis JR, Takata T, Slootweg PJ, eds. WHO Classification of Head and Neck Tumours. Geneva, Switzerland: WHO Press; 2017:134-136.
- Slootweg P, Eveson JW. Tumours of the oral cavity and oropharynx. In: Barnes L, Eveson JW, Reichart P, Sidransky D, eds. World Health Organization Classification of Tumours: Pathology and Genetics of Head and Neck Tumours. Lyon, France: IARC; 2005:164-167.
- 3. Chan JKC, Slootweg P. Introduction. In: El-Naggar AK, Chan JKC, Grandis JR, Takata T, Slootweg PJ, eds. WHO Classification of Head and Neck Tumours. Geneva, Switzerland: WHO Press; 2017:64-65.
- 4. Slootweg PJ, Grandis JR. Tumours of the hypopharynx, larynx and trachea and parapharyngeal space. In: El-Naggar AK, Chan JKC, Grandis JR, Takata T, Slootweg PJ, eds. WHO Classification of Head and Neck Tumours. Geneva, Switzerland: WHO Press; 2017:78-81.
- 5. Barnes L, Slootweg P, Tse LL, et al. Tumours of the hypopharynx, larynx and trachea. In: Barnes L, Eveson JW, Reichart P, Sidransky D, eds. World Health Organization Classification of Tumours:
- 6. Lydiatt WM, Ridge JA, Patel SG, et al. Oropharynx (p16 -) and hypopharynx. In: Amin MB, ed. AJCC Cancer Staging Manual. 8th ed. New York, NY: Springer; 2017.
- 7. O'Sullivan B, Lydiatt WM, Haughey BH, Brandwein-Gensler MS, Glastonbury CM, Shah JP. HPV mediated (p16+) oropharyngeal cancer. In: Amin MB, ed. AJCC Cancer Staging Manual. 8th ed. New York, NY: Springer; 2017.

C. Histologic Grade

For histologic types of carcinomas that are amenable to grading, 3 histologic grades are suggested, as shown below. For conventional squamous cell carcinoma, histologic grading as a whole does not perform well as a prognosticator.¹ Nonetheless, it should be recorded when applicable, as it is a basic tumor characteristic. Specifically, it is only applicable for HPV-unrelated/negative oropharyngeal carcinomas and hypopharyngeal carcinomas. HPV-mediated/positive squamous cell carcinoma is not graded, and nasopharyngeal carcinoma is typed as above but does not otherwise require grading.² Selecting either the most prevalent grade or the highest grade for this synoptic protocol is acceptable. Variants of squamous cell carcinoma (ie, verrucous, basaloid, etc) have an intrinsic biologic potential and currently do not appear to require grading.

Grade 1 Well differentiated

Grade 2 Moderately differentiated

Grade 3 Poorly differentiated

Grade X Cannot be assessed

The histologic (microscopic) grading of salivary gland carcinomas has been shown to be an independent predictor of behavior and plays a role in optimizing therapy. Further, there is often a positive correlation between histologic grade and clinical stage. 5.6.7.8 However, most salivary gland carcinoma types have an intrinsic biologic behavior, and attempted application of a universal grading scheme is merely a crude

surrogate. Thus, a generic grading scheme is no longer recommended for salivary gland carcinomas. Carcinoma types for which grading systems exist and are relevant are incorporated into histologic type. The 3 major categories that are amenable to grading include adenoid cystic carcinoma, mucoepidermoid carcinoma, and adenocarcinoma, not otherwise specified. 6.7.9

In some carcinomas, histologic grading may be based on growth pattern, such as in adenoid cystic carcinoma, for which a histologic high-grade variant has been recognized based on the percentage of solid growth. Those adenoid cystic carcinomas showing 30% or greater of solid growth pattern are considered to be histologically high-grade carcinomas. The histologic grading of mucoepidermoid carcinoma includes a combination of growth pattern characteristics (eg, cystic, solid, neurotropism) and cytomorphologic findings (eg, anaplasia, mitoses, necrosis). Adenocarcinomas, not otherwise specified, do not have a formalized grading scheme and are graded intuitively based on cytomorphologic features. Polymorphous adenocarcinomas are to be graded as per current WHO recommendations, though these are also graded intuitively as there are no listed criteria.

Carcinoma ex pleomorphic adenoma is subclassifed by histologic type and or grade and extent of invasion, the latter including minimally invasive, widely invasive, and intracapsular (noninvasive) cancers. Previously the cut-off for minimal invasion was designated as 1.5 mm; however, more recent studies have shown a favorable prognosis even with cut-offs of 4 mm to 6 mm.¹³ Thus, there is no agreement on an optimal cut-off. However, from a practical standpoint, the terms intracapsular, and minimally invasive should only be applied to uninodular tumors (as opposed to carcinomas arising in multinodular recurrent pleomorphic adenomas) with a well-delineated interface for which the entire lesional border has been microscopically evaluated. Prognosis has been linked to degree of invasion with noninvasive and minimally invasive cancers apparently having a better prognosis than invasive cancers.^{7,13,14}

References

- 1. Barnes L, Eveson JW, Reichart P, Sidransky D. WHO histological classification of tumours of the oral cavity and oropharynx. In: Barnes L, Eveson JW, Reichart P, Sidransky D, eds. World Health Organization Classification of Tumours: Pathology and Genetics of Head and Neck Tumours. Lyon, France: IARC; 2005:164.
- 2. O'Sullivan B, Lydiatt WM, Haughey BH, Brandwein-Gensler MS, Glastonbury CM, Shah JP. HPV mediated (p16+) oropharyngeal cancer. In: Amin MB, ed. AJCC Cancer Staging Manual. 8th ed. New York, NY: Springer; 2017.
- 3. Lee AWM, Lydiatt WM, Colevas AD, et al. Nasopharynx. In: Amin MB, ed. AJCC Cancer Staging Manual. 8th ed. New York, NY: Springer; 2017.
- 4. Chan JKC, Slootweg P. Introduction. In: El-Naggar AK, Chan JKC, Grandis JR, Takata T, Slootweg PJ, eds. WHO Classification of Head and Neck Tumours. Geneva, Switzerland: WHO Press; 2017:64-65.
- 5. Spiro RH, Thaler HT, Hicks WF, Kher UA, Huvos AH, Strong EW. The importance of clinical staging of minor salivary gland carcinoma. Am J Surg. 1991;162(4):330-336.
- 6. Spiro RH, Huvos AG, Strong EW. Adenocarcinoma of salivary origin: clinicopathologic study of 204 patients. Am J Surg. 1982;144(4):423-431.
- 7. Seethala RR. Histologic grading and prognostic biomarkers in salivary gland carcinomas. Adv Anat Pathol. 2011;18(1):29-45.
- 8. Kane WJ, McCaffrey TV, Olsen KD, Lewis JE. Primary parotid malignancies: a clinical and pathologic review. Arch Otolaryngol Head Neck Surg. 1991;117(3):307-315.
- 9. Szanto PA, Luna MA, Tortoledo ME, White RA. Histologic grading of adenoid cystic carcinoma of the salivary glands. Cancer. 1984;54(6):1062-1069.
- 10. Seethala RR, Dacic S, Cieply K, Kelly LM, Nikiforova MN. A reappraisal of the MECT1/MAML2 translocation in salivary mucoepidermoid carcinomas. Am J Surg Pathol. 2010;34(8):1106-1121.

- 11. Brandwein MS, Ivanov K, Wallace DI, et al. Mucoepidermoid carcinoma: a clinicopathologic study of 80 patients with special reference to histological grading. Am J Surg Pathol. 2001;25(7):835-845.
- 12. Auclair PL, Goode RK, Ellis GL. Mucoepidermoid carcinoma of intraoral salivary glands: evaluation and application of grading criteria in 143 cases. Cancer. 1992;69(8):2021-2030.
- 13. Williams MD, Ihrler S, Seethala RR. Carcinoma ex pleomorphic adenoma. In: El-Naggar AK, Chan JKC, Grandis JR, Takata T, Slootweg PJ, eds. WHO Classification of Head and Neck Tumours. Geneva, Switzerland: WHO Press; 2017:176-177.
- 14. Brandwein M, Huvos AG, Dardick I, Thomas MJ, Theise ND. Noninvasive and minimally invasive carcinoma ex mixed tumor: a clinicopathologic and ploidy study of 12 patients with major salivary tumors of low (or no?) malignant potential. Oral Surg Oral Med Oral Pathol Oral Radiol Endod. 1996;81(6):655-664.

D. Perineural Invasion

Traditionally, the presence of perineural invasion (neurotropism) is an important predictor of poor prognosis in head and neck cancer of virtually all sites. The presence of perineural invasion (neurotropism) in the primary cancer is associated with poor local disease control and regional control, as well as being associated with metastasis to regional lymph nodes. 1 Further, perineural invasion is associated with decrease in disease-specific survival and overall survival. There is conflicting data relative to an association between the presence of perineural invasion and the development of distant metastasis, with some studies showing an increased association with distant metastasis, while other studies showing no correlation with distant metastasis. The relationship between perineural invasion and prognosis is independent of nerve diameter.² Additionally, emerging evidence suggests that extratumoral perineural invasion may be more prognostically relevant. Although perineural invasion of small unnamed nerves may not produce clinical symptoms, the reporting of perineural invasion includes nerves of all sizes including small peripheral nerves (ie, less than 1 mm in diameter). Aside from the impact on prognosis, the presence of perineural invasion also guides therapy. Concurrent adjuvant chemoradiation therapy has been shown to improve outcomes in patients with perineural invasion (as well as in patients with extranodal extension and bone invasion).4.5 While oropharyngeal, hypopharyngeal, and nasopharyngeal site specific data are limited, given the significance relative to prognosis and treatment for head and neck cancers in general, perineural invasion is a required data element in the reporting at these sites as well.

References

- Smith BD, Haffty BG. Prognostic factoris in patients with head and neck cancer. In: Harrison LB, Sessions RB, Hong WK, eds. Head and Neck Cancer: A Multidisciplinary Approach. Philadelphia, PA: Lippincott Williams and Wilkins; 2009:51-75.
- Fagan JJ, Collins B, Barnes L, D'Amico F, Myers EN, Johnson JT. Perineural invasion in squamous cell carcinoma of the head and neck. Arch Otolaryngol Head Neck Surg. 1998;124(6):637-640.
- 3. Miller ME, Palla B, Chen Q, et al. A novel classification system for perineural invasion in noncutaneous head and neck squamous cell carcinoma: histologic subcategories and patient outcomes. Am J Otolaryngol. 2012;33(2):212-215.
- 4. Cooper JS, Pajak TF, Forastiere AA, et al. Postoperative concurrent radiotherapy and chemotherapy for high-risk squamous-cell carcinoma of the head and neck. N Engl J Med. 2004;350(19):1937-1944.
- Bernier J, Domenge C, Ozsahin M, et al. Postoperative irradiation with or without concomitant chemotherapy for locally advanced head and neck cancer. N Engl J Med. 2004;350(19):1945-1952.

E. Surgical Margins

Historically, documentation of margin status for many oropharyngeal and hypopharyngeal tumors was not possible, and they were not oncologically resected but rather treated with chemotherapy and radiation. With the advent of transoral robotic and laser surgery, however, intact resections have become increasingly common. Limited evidence suggests that at the very minimum, a positive margin is represented by invasive carcinoma present at margin (microscopic cut-through of tumor). Last Akin to other sites, there is no standard definition of a "close" margin, and definitions have ranged from 2 mm to 5 mm. Despite the paucity of data, in keeping with other sites, the distance from the nearest margin should be recorded.

For hypopharyngeal and HPV-negative oropharyngeal tumors, in situ disease and high-grade dysplasia is plausible, and if present at a margin, the margin is considered positive in line with other sites. When such lesions are identified in pharyngeal sites, it usually occurs in association with an invasive carcinoma. In this setting, the same criteria detailed in the oral cavity and laryngeal protocols apply (see Protocol for the Examination of Specimens from Patients with Carcinomas of the Lip and Oral Cavity and Protocol for the Examination of Specimens from Patients with Carcinomas of the Larynx).

For HPV-positive oropharyngeal carcinoma, in situ disease for practical purposes nonexistent, likely given their derivation from the specialized "lymphoepithelium" of tonsillar crypt.⁴

Nasopharyngeal tumors are still generally not resected and margin status is usually not able to be documented.

References

- 1. Weinstein GS, O'Malley BW, Jr., Snyder W, Sherman E, Quon H. Transoral robotic surgery: radical tonsillectomy. Arch Otolaryngol Head Neck Surg. 2007;133(12):1220-1226.
- 2. Rubek N, Channir HI, Charabi BW, et al. Primary transoral robotic surgery with concurrent neck dissection for early stage oropharyngeal squamous cell carcinoma implemented at a Danish head and neck cancer center: a phase II trial on feasibility and tumour margin status. Eur Arch Otorhinolaryngol. 2017;274(5):2229-2237.
- 3. Weiss BG, Ihler F, Wolff HA, et al. Transoral laser microsurgery for treatment for hypopharyngeal cancer in 211 patients. Head Neck. 2017.
- 4. Marur S, D'Souza G, Westra WH, Forastiere AA. HPV-associated head and neck cancer: a virus-related cancer epidemic. Lancet Oncol. 2010;11(8):781-789.

F. Orientation of Specimen

Complex specimens should be examined and oriented with the assistance of the operating surgeon(s). Direct communication between the surgeon and pathologist is a critical component in specimen orientation and proper sectioning. Whenever possible, the tissue examination request form should include a drawing or photograph of the resected specimen showing the extent of the tumor and its relation to the anatomic structures of the region. The lines and extent of the resection can be depicted on preprinted adhesive labels and attached to the surgical pathology request forms.

G. Lymph Nodes

Measurement of Tumor Metastasis

The cross-sectional diameter of the largest lymph node metastasis (not the lymph node itself) is measured in the gross specimen at the time of macroscopic examination or, if necessary, on the histologic slide at the time of microscopic examination.^{1.2}

Special Procedures for Lymph Nodes

The risk of regional (cervical neck) nodal spread from cancers of the pharynx is high. The majority of metastatic carcinomas to the cervical lymph nodes take origin from a head and neck primary carcinoma. The most common histologic type of carcinoma to metastasize to cervical neck lymph nodes is squamous cell carcinoma. Cervical nodal metastases may occur in the setting of an unknown primary carcinoma referred to as metastatic cervical carcinoma with an unknown primary (CUP).

As per AJCC 8th edition guidelines,³ 3 separate approaches are employed to stage patients who present with an occult primary tumor. The primary T category is described as T0 and the N category is designated according to the respective anatomic site based on Epstein-Barr virus (EBV) and HPV status:

- 1. Patients with EBV-related cervical adenopathy are staged according to N staging in nasopharynx.
- 2. Patients with HPV-mediated (positive) cervical adenopathy are staged according to N staging in HPV-mediated/ p16 positive oropharyngeal cancer.
- 3. All other patients with EBV-unrelated and HPV-unrelated cervical adenopathy are staged according to the generic N stage category used for the other head and neck sites, and for unknown primary.

This takes into account the site-specific differences in prognostic impact for metastatic nodal disease. Both HPV- and EBV-driven nodal metastases are typically nonkeratinizing, with the former often being cystic. When encountering this morphology, HPV and EBV testing as suggested in the CAP Head and Neck Biomarker template is critical.

Aside from these, no additional special techniques are required other than routine histology for the assessment of nodal metastases. Immunohistochemistry and polymerase chain reaction (PCR) to detect isolated tumor cells are considered investigational techniques at this time.

Regional Lymph Nodes (pN0): Isolated Tumor Cells

Isolated tumor cells (ITCs) are single cells or small clusters of cells not more than 0.2 mm in greatest dimension. While the generic recommendation is that for lymph nodes with ITCs found by either histologic examination, immunohistochemistry, or nonmorphologic techniques (eg, flow cytometry, DNA analysis, PCR amplification of a specific tumor marker), they should be classified as N0 or M0, respectively. Evidence for the validity of this practice in head and neck squamous cell carcinoma and other histologic subtypes is lacking. In fact, rare studies relevant to head and neck sites indicate that isolated tumor cells may actually be a poor prognosticator in terms of local control. §

Lymph Node Number

For assessment of pN, a selective neck dissection will ordinarily include 10 or more lymph nodes, and a comprehensive neck dissection (radical or modified radical neck dissection) will ordinarily include 15 or more lymph nodes. Examination of fewer tumor-free nodes still mandates a pN0 designation.

Classification of Neck Dissection

- 1. Radical neck dissection
- 2. Modified radical neck dissection, internal jugular vein and/or sternocleidomastoid muscle spared
- 3. Selective neck dissection (SND), as specified by the surgeon (Figure 3), defined by dissection of less than the 5 traditional levels of a radical and modified radical neck dissection. The following dissections are now under this category.
 - a. Supraomohyoid neck dissection
 - b. Posterolateral neck dissection

- c. Lateral neck dissection
- d. Central compartment neck dissection
- 4. Superselective neck dissection (SSND), a relatively new term defined by dissection of the fibrofatty elements of 2 or less levels. 10
- 5. Extended radical neck dissection, as specified by the surgeon

For purposes of pathologic evaluation, lymph nodes are organized by levels as shown in Figure 4.

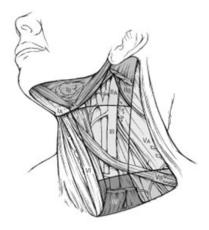

Figure 4. The six sublevels of the neck for describing the location of lymph nodes within levels I, II, and V. Level IA, submental group; level IB, submandibular group; level IIA, upper jugular nodes along the carotid sheath, including the subdigastric group; level IIB, upper jugular nodes in the submuscular recess; level VA, spinal accessory nodes; and level VB, the supraclavicular and transverse cervical nodes. From Flint PW et al, eds. *Cummings Otolaryngology: Head and Neck Surgery.* 5th ed. Philadelphia, PA; Saunders: 2010. Reproduced with permission © Elsevier.

In order for pathologists to properly identify these nodes, they must be familiar with the terminology of the regional lymph node groups and with the relationships of those groups to the regional anatomy. Which lymph node groups surgeons submit for histopathologic evaluation depends on the type of neck dissection they perform. Therefore, surgeons must supply information on the types of neck dissections that they perform and on the details of the local anatomy in the specimens they submit for examination or, in other manners, orient those specimens for pathologists.

If it is not possible to assess the levels of lymph nodes (for instance, when the anatomic landmarks in the excised specimens are not specified), then the lymph node levels may be estimated as follows: level II, upper third of internal jugular (IJ) vein or neck specimen; level III, middle third of IJ vein or neck specimen; level IV, lower third of IJ vein or neck specimen, all anterior to the sternocleidomastoid muscle.

Level I. Submental Group (Sublevel IA)

Lymph nodes within the triangular boundary of the anterior belly of the digastric muscles and the hyoid bone.

Level I. Submandibular Group (Sublevel IB)

Lymph nodes within the boundaries of the anterior and posterior bellies of the digastric muscle and the body of the mandible. The submandibular gland is included in the specimen when the lymph nodes within this triangle are removed.

Level II. Upper Jugular Group (Sublevels IIA and IIB)

Lymph nodes located around the upper third of the internal jugular vein and adjacent spinal accessory nerve extending from the level of the carotid bifurcation (surgical landmark) or hyoid bone (clinical landmark) to the skull base. The posterior boundary is the posterior border of the sternocleidomastoid muscle, and the anterior boundary is the lateral border of the stylohyoid muscle.

Level III. Middle Jugular Group

Lymph nodes located around the middle third of the internal jugular vein extending from the carotid bifurcation superiorly to the omohyoid muscle (surgical landmark), or cricothyroid notch (clinical landmark) inferiorly. The posterior boundary is the posterior border of the sternocleidomastoid muscle, and the anterior boundary is the lateral border of the sternohyoid muscle.

Level IV. Lower Jugular Group

Lymph nodes located around the lower third of the internal jugular vein extending from the omohyoid muscle superiorly to the clavicle inferiorly. The posterior boundary is the posterior border of the sternocleidomastoid muscle, and the anterior boundary is the lateral border of the sternohyoid muscle.

Level V. Posterior Triangle Group (Sublevels VA and VB)

This group comprises predominantly the lymph nodes located along the lower half of the spinal accessory nerve and the transverse cervical artery. The supraclavicular nodes are also included in this group. The posterior boundary of the posterior triangle is the anterior border of the trapezius muscle, the anterior boundary of the posterior triangle is the posterior border of the sternocleidomastoid muscle, and the inferior boundary of the posterior triangle is the clavicle.

Level VI. Anterior (Central) Compartment

Lymph nodes in this compartment include the pre- and paratracheal nodes, precricoid (Delphian) node, and the perithyroidal nodes, including the lymph nodes along the recurrent laryngeal nerve. The superior boundary is the hyoid bone, the inferior boundary is the suprasternal notch, the lateral boundaries are the common carotid arteries, and the posterior boundary by the prevertebral fascia.

Level VII. Superior Mediastinal Lymph Nodes

Metastases at level VII are considered regional lymph node metastases; all other mediastinal lymph node metastases are considered distant metastases.

Lymph node groups removed from areas not included in the above levels, eg, scalene, suboccipital, and retropharyngeal, should be identified and reported from all levels separately. When staging lymph node involvement by metastases from nasopharyngeal carcinoma, the supraclavicular fossa refers to a triangular region, the base of which is the superior margin of the clavicle between its sternal and lateral ends, and the apex of which is the point where the neck meets the shoulder. This includes caudal portions of Levels IV and V (see above). All cancers metastatic to the posterior nodes in the supraclavicular fossa are designated as N3b. Midline nodes are considered ipsilateral nodes.

Extranodal Extension

The status of cervical lymph nodes is the single most important prognostic factor in aerodigestive cancer. All macroscopically negative or equivocal lymph nodes should be submitted in toto. Grossly positive nodes may be partially submitted for microscopic documentation of metastasis. For HPV-unrelated/p16-negative oropharyngeal cancers and hypopharyngeal cancers, reporting of lymph nodes containing metastasis should include whether there is presence or absence of extranodal extension (ENE),¹¹ which is now part of N staging for these tumor types. This finding consists of extension of metastatic tumor, present within the

confines of the lymph node, through the lymph node capsule into the surrounding connective tissue, with or without associated stromal reaction. A distance of extension from the native lymph node capsule is now suggested (but not yet required) with the proposed stratification of ENE into ENE_{ma} (greater than 2 mm) and ENE_{mi} (less than or equal to 2 mm). 12.13.14.15 However, pitfalls in the measurement (ie, in larger, matted lymph nodes, in nodes post fine-needle aspiration, and in nodes with near total replacement of lymph node architecture) and the disposition of soft tissue deposits is still not resolved. In general, absence of ENE in a large (greater than 3 cm) lymph node, especially with traversing fibrous bands, should be viewed with skepticism. Soft tissue deposits for lymph node metastases based on limited studies appear to be the equivalent of a positive lymph node with ENE and should be recorded as such. 16

However, ENE does not appear to be as prognostically relevant for HPV-mediated/p16-positive and nasopharyngeal cancers. While it may be recorded, it is not required under AJCC guidelines. Measurement of Tumor Metastasis

References

- 1. Cooper JS, Pajak TF, Forastiere AA, et al. Postoperative concurrent radiotherapy and chemotherapy for high-risk squamous-cell carcinoma of the head and neck. N Engl J Med. 2004;350(19):1937-1944.
- 2. Bernier J, Domenge C, Ozsahin M, et al. Postoperative irradiation with or without concomitant chemotherapy for locally advanced head and neck cancer. N Engl J Med. 2004;350(19):1945-1952.
- 3. Patel SG, Lydiatt WM, Ridge JA, et al. Cervical lymph nodes and unknown primary tumors of the head and neck. In: Amin MB, ed. AJCC Cancer Staging Manual. 8th ed. New York, NY: Springer; 2017.
- 4. Sobin LH, Gospodarowicz MK, Wittekind CH, eds. TNM Classification of Malignant Tumours. New York: Wiley-Liss; 2009.
- 5. Singletary SE, Greene FL, Sobin LH. Classification of isolated tumor cells: clarification of the 6th edition of the American Joint Committee on Cancer Staging Manual. Cancer. 2003;98(12):2740-2741.
- 6. Broglie MA, Haerle SK, Huber GF, Haile SR, Stoeckli SJ. Occult metastases detected by sentinel node biopsy in patients with early oral and oropharyngeal squamous cell carcinomas: Impact on survival. Head Neck. 2013;35(5):660-666.
- 7. Ferlito A, Robbins KT, Shah JP, et al. Proposal for a rational classification of neck dissections. Head Neck. 2011;33(3):445-450.
- 8. Robbins KT, Shaha AR, Medina JE, et al. Consensus statement on the classification and terminology of neck dissection. Arch Otolaryngol Head Neck Surg. 2008;134(5):536-538.
- 9. Seethala RR. Current state of neck dissection in the United States. Head Neck Pathol. 2009;3(3):238-245.
- 10. Suarez C, Rodrigo JP, Robbins KT, et al. Superselective neck dissection: rationale, indications, and results. Eur Arch Otorhinolaryngol. 2013.
- 11. Ebrahimi A, Gil Z, Amit M. International Consortium for Outcome Research (ICOR) in Head and Neck Cancer. Primary tumor staging for oral cancer and a proposed modification incorporating depth of invasion: an international multicenter retrospective study. JAMA Otolaryngol Head Neck Surg. 2014;140(12):1138-1148.
- 12. Ridge JA, Lydiatt WM, Patel SG, et al. Lip and oral cavity. In: Amin MB, ed. AJCC Cancer Staging Manual. 8th ed. New York, NY: Springer; 2017.
- 13. Ebrahimi A, Clark JR, Amit M, et al. Minimum nodal yield in oral squamous cell carcinoma: defining the standard of care in a multicenter international pooled validation study. Ann Surg Oncol. 2014;21(9):3049-3055.
- 14. Prabhu RS, Hanasoge S, Magliocca KR, et al. Extent of pathologic extracapsular extension and outcomes in patients with nonoropharyngeal head and neck cancer treated with initial surgical resection. Cancer. 2014;120(10):1499-1506.

- 15. Dunne AA, Muller HH, Eisele DW, Kessel K, Moll R, Werner JA. Meta-analysis of the prognostic significance of perinodal spread in head and neck squamous cell carcinomas (HNSCC) patients. Eur J Cancer. 2006;42(12):1863-1868.
- Jose J, Moor JW, Coatesworth AP, Johnston C, MacLennan K. Soft tissue deposits in neck dissections of patients with head and neck squamous cell carcinoma: prospective analysis of prevalence, survival, and its implications. Arch Otolaryngol Head Neck Surg. 2004;130(2):157-160.
- 17. O'Sullivan B, Lydiatt WM, Haughey BH, Brandwein-Gensler MS, Glastonbury CM, Shah JP. HPV mediated (p16+) oropharyngeal cancer. In: Amin MB, ed. AJCC Cancer Staging Manual. 8th ed. New York, NY: Springer; 2017.
- 18. Lee AWM, Lydiatt WM, Colevas AD, et al. Nasopharynx. In: Amin MB, ed. AJCC Cancer Staging Manual. 8th ed. New York, NY: Springer; 2017.

H. TNM and Stage Groupings

The protocol recommends the TNM staging system of the American Joint Committee on Cancer and the International Union Against Cancer for the oropharynx, nasopharynx, and hypopharynx. 1.2.3 AJCC 8th edition staging has introduced several changes. Notably HPV-mediated (p16-positive) squamous cell carcinomas of the oropharynx have their own staging system, with respect to both T and N stage. ENE is not relevant to this category and is not incorporated into the N stage. However, ENE is still required for N staging of HPV-unrelated (p16-negative) squamous cell carcinoma and hypopharyngeal carcinomas. For nasopharyngeal carcinomas, T stage has been revised. The extent of structural involvement for T2 and T4 in particular have been redefined. T2 denotes tumors with extension to parapharyngeal space and/or adjacent soft tissue involvement (medial pterygoid, lateral pterygoid, prevertebral muscles). T4 indicates tumor with intracranial extension, involvement of cranial nerves, hypopharynx, orbit, parotid gland, and/or extensive soft tissue infiltration beyond the lateral surface of the lateral pterygoid muscle. Additionally, N stage for nasopharyngeal squamous cell carcinoma has been simplified, removing N3a and N3b substratification. The anatomic border for defining N3 has been revised from supraclavicular fossa (Level VB) to caudal border of the cricoid cartilage (Level IV, and VB). T and N anatomic definitions are summarized in Figure 3.

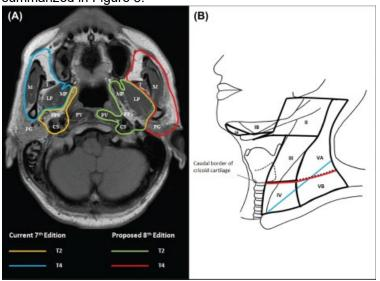

Figure 3. Differences in defining criteria between the 7th edition and the 8th edition for staging of NPC: (A) changing the extent of soft tissue involvement as T2 and T4 criteria. Abbreviations: CS = carotid space, LP = lateral pterygoid muscle, M = masseter muscle, MP = medial pterygoid muscle, PG = parotid gland, PPS = parapharyngeal space, PV = prevertebral muscle, T = temporalis muscle; (B) replacing supraclavicular

fossa (blue) by lower neck, ie, below caudal border of cricoid cartilage (red) as N3 criteria. From *AJCC Cancer Staging Manual*. 8th ed. New York: Springer; 2017. © American Joint Committee on Cancer. Reproduced with permission.

The 8th edition of the AJCC staging of head and neck cancers includes mucosal melanomas; this does not show significant changes from the 7th edition. Approximately two-thirds of mucosal melanomas arise in the sinonasal tract, one-quarter are found in the oral cavity, and the remainder occur only sporadically in other mucosal sites of the head and neck. Even small cancers behave aggressively with high rates of recurrence and death. To reflect this aggressive behavior, primary cancers limited to the mucosa are considered T3 lesions. Advanced mucosal melanomas are classified as T4a and T4b. The anatomic extent criteria to define *moderately advanced* (T4a) and *very advanced* (T4b) disease are given below. The AJCC staging for mucosal melanomas does not provide for the histologic definition of a T3 lesion; as the majority of mucosal melanomas are invasive at presentation, mucosal-based melanomas (T3 lesions) include those lesions that involve either the epithelium and/or lamina propria of the involved site. Rare examples of in situ mucosal melanomas occur, but in situ mucosal melanomas are excluded from staging, as they are extremely rare.⁵

Carcinomas of minor salivary glands of the upper aerodigestive tract site, including the oral cavity, are staged according to schemes corresponding to the anatomic site of occurrence. There is no currently accepted staging for central (primary intraosseous) salivary gland tumors.

By AJCC/UICC convention, the designation "T" refers to a primary tumor that has not been previously treated. The symbol "p" refers to the pathologic classification of the TNM, as opposed to the clinical classification, and is based on clinical stage information supplemented/modified by operative findings and gross and microscopic evaluation of the resected specimens. pT entails a resection of the primary tumor or biopsy adequate to evaluate the highest pT category, pN entails removal of nodes adequate to validate lymph node metastasis, and pM implies microscopic examination of distant lesions. Clinical classification (cTNM) is usually carried out by the referring physician before treatment during initial evaluation of the patient or when pathologic classification is not possible.

Pathologic staging is usually performed after surgical resection of the primary tumor. Pathologic staging depends on pathologic documentation of the anatomic extent of disease, whether or not the primary tumor has been completely removed. If a biopsied tumor is not resected for any reason (eg, when technically unfeasible) and if the highest T and N categories or the M1 category of the tumor can be confirmed microscopically, the criteria for pathologic classification and staging have been satisfied without total removal of the primary cancer.

TNM Descriptors

For identification of special cases of TNM or pTNM classifications, the "m" suffix and "y" and "r" prefixes are used. Although they do not affect the stage grouping, they indicate cases needing separate analysis.

The "m" suffix indicates the presence of multiple primary tumors in a single site and is recorded in parentheses: pT(m)NM.

<u>The "y" prefix</u> indicates those cases in which classification is performed during or following initial multimodality therapy (ie, neoadjuvant chemotherapy, radiation therapy, or both chemotherapy and radiation therapy). The cTNM or pTNM category is identified by a "y" prefix. The ycTNM or ypTNM categorizes the extent of tumor actually present at the time of that examination. The "y" categorization is not an estimate of tumor prior to multimodality therapy (ie, before initiation of neoadjuvant therapy).

<u>The "r" prefix</u> indicates a recurrent tumor when staged after a documented disease-free interval, and is identified by the "r" prefix: rTNM.

Additional Descriptors

Residual Tumor (R)

Tumor remaining in a patient after therapy with curative intent (eg, surgical resection for cure) is categorized by a system known as R classification, shown below.

- RX Presence of residual tumor cannot be assessed
- R0 No residual tumor
- R1 Microscopic residual tumor
- R2 Macroscopic residual tumor

For the surgeon, the R classification may be useful to indicate the known or assumed status of the completeness of a surgical excision. For the pathologist, the R classification is relevant to the status of the margins of a surgical resection specimen. That is, tumor involving the resection margin on pathologic examination may be assumed to correspond to residual tumor in the patient and may be classified as macroscopic or microscopic according to the findings at the specimen margin(s).

References

- 1. Lydiatt WM, Ridge JA, Patel SG, et al. Oropharynx (p16 -) and hypopharynx. In: Amin MB, ed. AJCC Cancer Staging Manual. 8th ed. New York, NY: Springer; 2017.
- O'Sullivan B, Lydiatt WM, Haughey BH, Brandwein-Gensler MS, Glastonbury CM, Shah JP. HPV mediated (p16+) oropharyngeal cancer. In: Amin MB, ed. AJCC Cancer Staging Manual. 8th ed. New York, NY: Springer; 2017.
- 3. Lee AWM, Lydiatt WM, Colevas AD, et al. Nasopharynx. In: Amin MB, ed. AJCC Cancer Staging Manual. 8th ed. New York, NY: Springer: 2017.
- 4. Pan JJ, Ng WT, Zong JF, et al. Proposal for the 8th edition of the AJCC/UICC staging system for nasopharyngeal cancer in the era of intensity-modulated radiotherapy. Cancer. 2015;122(4):546-558.
- 5. Lydiatt WM, Brandwein-Gensler MS, Kraus DH, Mukherji SK, Ridge JA, Shah JP. Mucosal melanoma of the head and neck. In: Amin MB, ed. AJCC Cancer Staging Manual. 8th ed. New York, NY: Springer; 2017.

I. Dysplasia of the Upper Aerodigestive Tract (UADT)

The concept of epithelial precursor lesions, including dysplasia and carcinoma in situ of the oropharyngeal (base of tongue and tonsils) and nasopharyngeal mucosa, are not well defined. In biopsies of nasopharyngeal carcinoma, only a minority of cases (less than 10%) will have an in situ component. Further, carcinoma in situ of the oropharynx and nasopharynx as confirmed by biopsy to rule out an invasive carcinoma component is very rare. Histologically, carcinoma in situ of the oropharynx and nasopharynx may be confined to the surface or crypt epithelium without invasive carcinoma and, when present, are most often of the nonkeratinizing type. Hypopharyngeal precursor lesions are rarely identified as hypopharyngeal cancers by virtue of their anatomic site and often remain clinically quiescent commonly presenting as invasive carcinomas.

References

1. Chan JKC, Pilch BZ, Bray F, et al. Nasopharyngeal carcinoma. In: Barnes L, Eveson JW, Reichart P, Sidransky D, eds. World Health Organization Classification of Tumours: Pathology and Genetics of Head and Neck Tumours. Lyon, France: IARC; 2005:85-97.

J. Scope of Guidelines

The reporting of pharynx cancer including the lip is facilitated by the provision of a case summary illustrating the features required for comprehensive patient care. However, there are many cases in which the individual practicalities of applying such a case summary may not be straightforward. Common examples include finding the prescribed number of lymph nodes, trying to determine the levels of the radical neck dissection, and determining if isolated tumor cells in a lymph node represent metastatic disease. Case summaries have evolved to include clinical, radiographic, morphologic, immunohistochemical, and molecular results in an effort to guide clinical management. Adjuvant and neoadjuvant therapy can significantly alter histologic findings, making accurate classification an increasingly complex and demanding task. This protocol tries to remain simple while still incorporating important pathologic features as proposed by the American Joint Committee on Cancer (AJCC) cancer staging manual, the World Health Organization (WHO) classification of tumors, the TNM classification, the American College of Surgeons Commission on Cancer, and the International Union on Cancer (UICC). This protocol is to be used as a guide and resource, an adjunct to diagnosing and managing cancers of the pharynx in a standardized manner. It should not be used as a substitute for dissection or grossing techniques and does not give histologic parameters to reach the diagnosis. Subjectivity is always a factor, and elements listed are not meant to be arbitrary but are meant to provide uniformity of reporting across all the disciplines that use the information. It is a foundation of practical information that will help to meet the requirements of daily practice to benefit both clinicians and patients alike.